

INTERNATIONAL AYURVEDIC MEDICAL JOURNAL



Case Report

ISSN: 2320-5091

Impact Factor: 6.719

AYURVEDIC MANAGEMENT OF KITIBHA KUSTHA W.S.R EXFOLIATIVE DERMA-TITIS: A CASE REPORT

Ajith Kumar¹, Chidanand Kalburgi²

¹2nd year PG Scholar, Department of Rasashastra & Bhaisajya Kalpana, KLE Shri B. M. K Ayurveda Mahavidyalaya, Belagavi, Karnataka. India

²Final year PG Scholar, Department of Kaumarabhritya, KLE Shri B. M. K Ayurveda Mahavidyalaya, Belagavi, Karnataka. India

Corresponding Author: dr.chidanandk0804@gmail.com.

https://doi.org/10.46607/iamj6310072022

(Published Online: July 2022)

Open Access © International Ayurvedic Medical Journal, India 2022 Article Received: 21/06/2022 - Peer Reviewed: 02/07/2022 - Accepted for Publication: 08/07/2022

Check for updates

ABSTRACT

Kitibha Kustha is one type of *Kshoudra Kustha*, The Symptoms include *Katina*, *Shyava varna*, *Kina khara sparsha*, *Parusha*.¹ Skin diseases are caused by taking incompatible & unsuitable food, eating during indigestion, suppression of urges, faulty use of unction, etc. sinful activities & ripening of the previous deed.² Exfoliative Dermatitis (ED) is a severe cutaneous inflammatory disease involving more than 90% of the body surface. Generalized erythema, scaling, irritation, and the feeling of cold & malaise are common features. The term erythroderma is also used interchangeable irrespective of the degree of scaling. In chronic cases body hair may be shed, skin gets thickened & lichenified. Palm & sole show severe scaling & fissuring. The lymph nodes may be enlarged due to dermatopathic lymphadenopathy having rubbery consistency. Hypothermia, tachycardia, high output cardiac failure & pedal edema.³ Exfoliative dermatitis is also called Erythroderma. Exfoliative dermatitis can be an outcome of a wide variety of the following cutaneous & systemic disorders: Psoriasis (25%), Eczema (20%), Medicated drugs (15%), Other dermatological disorders (15%), Unknown (25%).⁴ Exfoliative Dermatitis may pre-run cancer or run concurrently with cancer like cutaneous T cell lymphoma, Sezary syndrome, etc.⁵ Exfoliative dermatitis causes, and classification based upon etiology. Exfoliative dermatitis (Wilson): It is a form of a red, scaly plaque on the trunk which spread to become generalized in a couple of weeks' time. Exfoliative dermatitis (Hebra): It is not too

greatly thickened, scaling is finer, and chronic cases end fatally. Epidemic Exfoliative dermatitis (Savill): It is one of the pandemics that occurs, in a few others have also been reported. A chronic cutaneous disorder characterized by follicular, conical, pinkish papules covered with scale or horny plugs with hair curled on top. These papules are usually found on the back of the fingers & hands.⁶ The etiology is unknown, but an inherited metabolic defect may be the underlying cause. Diarrhoea and pneumonia are the usual complications.⁷

Keywords: Kitibha kustha, Exfoliative dermatitis, Ayurvedic management.

INTRODUCTION

A 50yr male patient from Kundapura, Udupi, came with complaints of severe itching and powder discharge from the body specially in the back region, legs, and arms in the last 3 months. The patient was completely depressed because of this skin problem. The condition is associated with a burning sensation after itchiness and continues powder discharge from the body. There is no history of hypertension and diabetes, and there is not any significant family history related to the above-said problems.

Personal history:

Bowel: Constipation ++ Micturition: Clear Appetite: Good Sleep: Sound Diet: Mixed diets Habits: Alcoholic **On examination:** Site: Back region, both the arms, foot region Colour: White scally Discharge: White powder ++ Redness: Mild Spreading: Yes **Diagnosis** In ayurveda, it comes under *Kitibha Kustha*, according to modern science they have considered it as Exfolia-

tive dermatitis or Exfoliative psoriasis.

Follow-ups	Details	Treatment
1 st visit	C/o severe itching, dryness, and powder discharge in the Back region, both the arms, foot region.	 <i>Patola katurohinyadi Kashaya</i>: 15ml thrice daily after food with warm water for 15 days. <i>Arogyavardini Vati</i>: 1 Tablet thrice a day after food for 15days.⁸ <i>Aragvada Kashaya</i>: 15ml thrice a day after food for 15days. <i>Mahatiktaka Gritha</i>: 1 teaspoon 1 hour before food for 15days.⁹ <i>Brihath dantapaladi taila</i>: For local application after warming the oil for 15 days. <i>Siddarthaka snana churna</i>: For taking bath.¹⁰ Advised all pathyapathya for better results.
2 nd visit	Itching reduced after 6days of medica- tion. Dryness and powder discharge were also completely reduced. No fresh complaints are seen.	 Haridrakhanda: 2 teaspoons with warm milk after food has been advised for 15days. Triphala churna: 2 teaspoons with warm water before food for 5 days.¹¹ Mahatiktaka Gritha: 1 teaspoon 1 hour before food.¹² Brihath dantapaladi taila: For local application after warming the oil.

Details of the Treatment

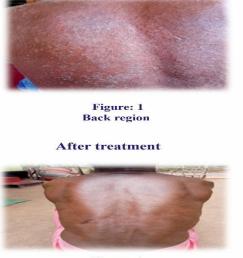

Before treatment

Figure: 4 Back region



Figure: 2 Arm region



Figure:5 Arm region

DISCUSSION

The patient complained of severe itching and powder discharge from the body specially in the back region, legs, and arms. In this condition, we can go through the above-mentioned line of treatment based on the Doshik involvement. There will be an involvement of *Pitta* in all types of skin manifestation but here we can see the vitiation of Vata and kapha dosha along with *Pitta dosha*, as we know that *Rukshata* is the prime symptom of Vata dosha and kandu is the main symptom of Kapha dosha. Here we were given the Vatakaphara line of management. Patola katurohinyadi Kashaya which acts as Nitya Virechaka and balances Pitta and Kapha dosha, Arogyavardini Vati balances Tridosha and mainly helps in the treatment of Pakvashayagatha vata, Argavadhadi kashaya its helpful to treat Kapha and Pitta involvement, Mahatiktaka Gritha 'Gritham pithanilaharam' it helps to reduce kandu, rakta dosha, and balances Pitta and Vata, Brihath dantapaladi taila for itching and dryness and skin rejuvenation, Siddhartha snana churna has given for Kandu, Daha, and complexion. Haridrakhanda for all types of skin ailments and Triphala churna acts as Rasayana and immunomodulatory action. Here we have followed the Kushtahara line of treatment.

CONCLUSION

An overall treatment shows effective management of *Kitibha kustha* in *Ayurveda*. Here we have undergone the *Vata Kaphahara* line of treatment. In 1st follow up we had seen 70% of the result. After 2nd follow-up, we had seen 100% of the results. Ayurvedic treatment in the case of Exfoliative dermatitis is more effective compared to the modern line of treatment without any complications.

REFERENCES

- 1. Sharma Priya Vrata, Charaka samhita of Agnivesha, Chapter: Kustha chikitsa:7, Chaukhamba Sanskrit Pratishthan, Varanasi, Reprint: 2015, Page no: 184.
- Sharma Priya Vrata, Dalhan's Sushruta Samhita, Chapter: 9, Chaukhambha Visvabharati, Varanasi, Reprint: 2018, Page no: 358.
- Bansal Ramesh, Essentials in Dermatology, Venereology & Leprology, Chapter 5: Eczema, Jaypee Brothers Medical Publishers, First Edition: 2015, Page no: 129-130.
- Bansal Ramesh, Essentials in Dermatology, Venereology & Leprology, Chapter 5: Eczemas, Jaypee Brothers Medical Publishers, First Edition: 2015, Page no: 130-131.
- 5. Gupta Lalit Kumar, IADVL's CONCISE TEXTBOOK OF DERMATOLOGY, Chapter 24: Skin signs in

internal disease, Jaypee brothers' medical publication, 2^{ND} Edition: 2019, Page no: 335.

- Behl P.H. PRACTICE OF DERMATOLOGY, Chapter 5: Erythemato-squamous, CBS Publishers & Disturbance Pvt. Ltd. Reprint: 2017, Page no: 260-261.
- Behl P.H. PRACTICE OF DERMATOLOGY, Chapter
 5: Erythemato-squamous, CBS Publishers & Disturbance Pvt. Ltd. Reprint: 2017, Page no: 262-264.
- 8. Sharma Priya Vrata, Charaka samhita of Agnivesha, Chapter: Kustha chikitsa: 7, Chaukhamba Sanskrit Pratishthan, Reprint: 2015, Page no: 189.
- 9. Sharma Priya Vrata, Charaka samhita of Agnivesha, Chapter: Kustha chikitsa: 7, Chaukhamba Sanskrit Pratishthan, Reprint: 2015, Page no: 199.
- Sharma Priya Vrata, Charaka samhita of Agnivesha, Chapter: Kustha chikitsa: 7, Chaukhamba Sanskrit Pratishthan, Reprint: 2015, Page no: 193.

- 11. Sharma Priya Vrata, Charaka samhita of Agnivesha, Chapter: Kustha chikitsa: 7, Chaukhamba Sanskrit Pratishthan, Reprint: 2015, Page no: 194.
- 12. Sharma Priya Vrata, Charaka samhita of Agnivesha, Chapter: Kustha chikitsa: 7, Chaukhamba Sanskrit Pratishthan, Reprint: 2015, Page no: 199.

Source of Support: Nil Conflict of Interest: None Declared

How to cite this URL: Ajith Kumar & Chidanand Kalburgi.: Ayurvedic Management of Kitibha Kustha W.S.R Exfoliative Dermatitis: A Case Report. International Ayurvedic Medical Journal {online} 2022 {cited July 2022} Available from: http://www.iamj.in/posts/images/upload/2012_2015.pdf